1/8

FIG. 1



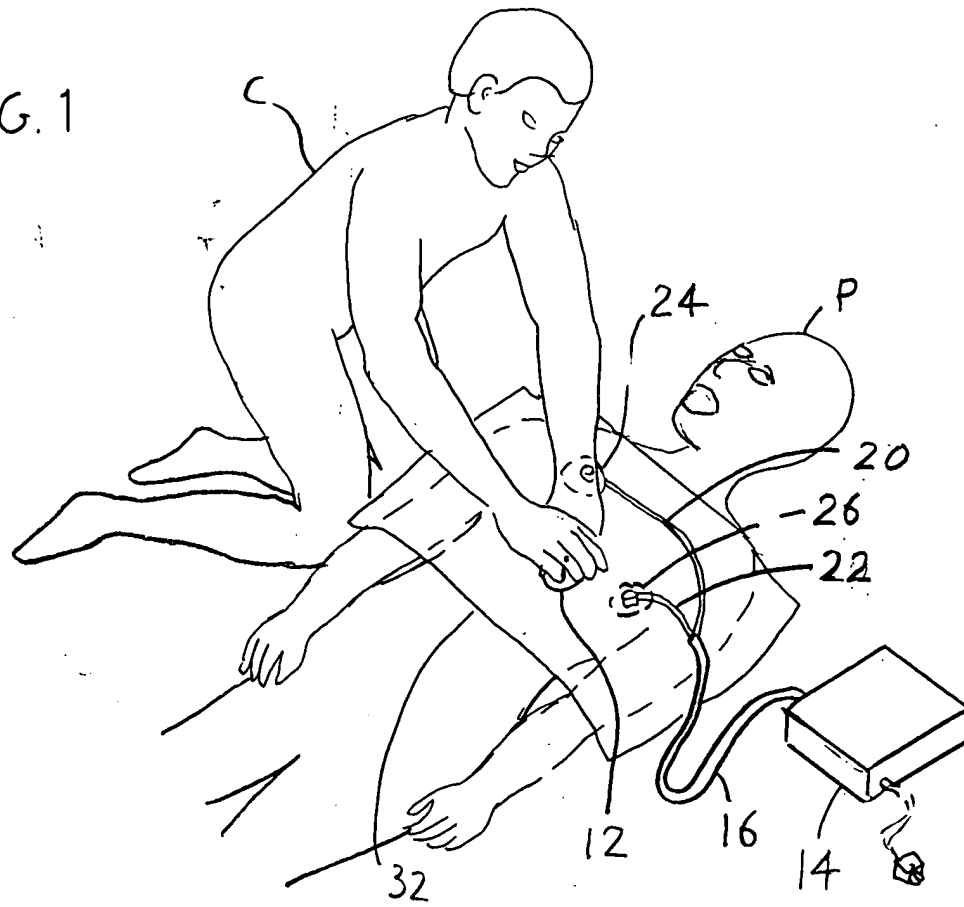

BEST AVAILABLE COPY



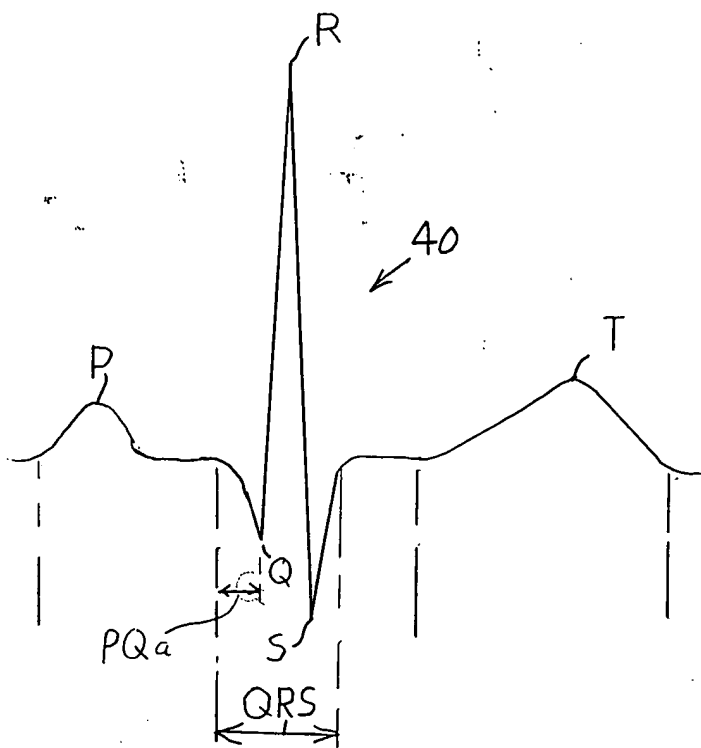

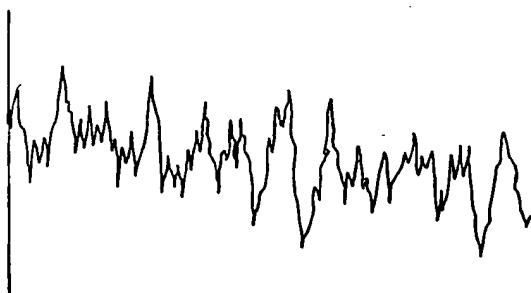

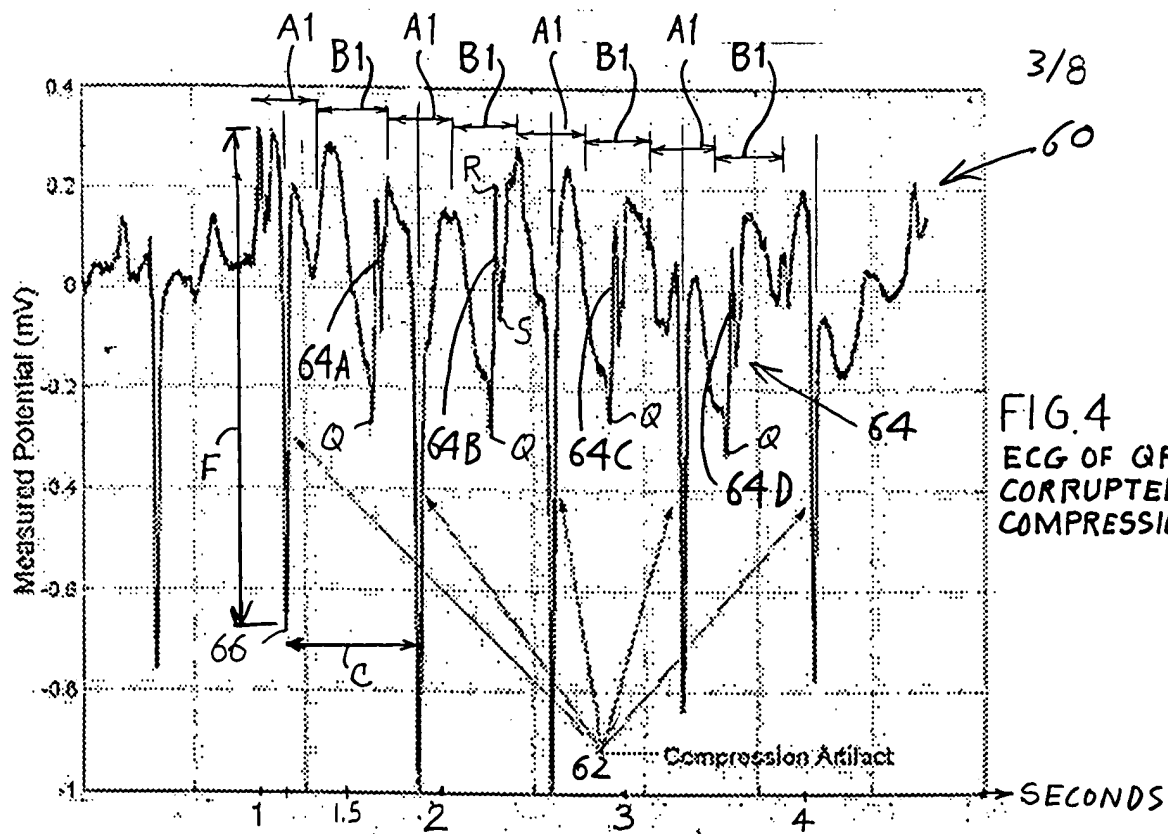

FIG. 4  
ECG OF QRS COMPLEX  
CORRUPTED BY  
COMPRESSION ARTIFACTS

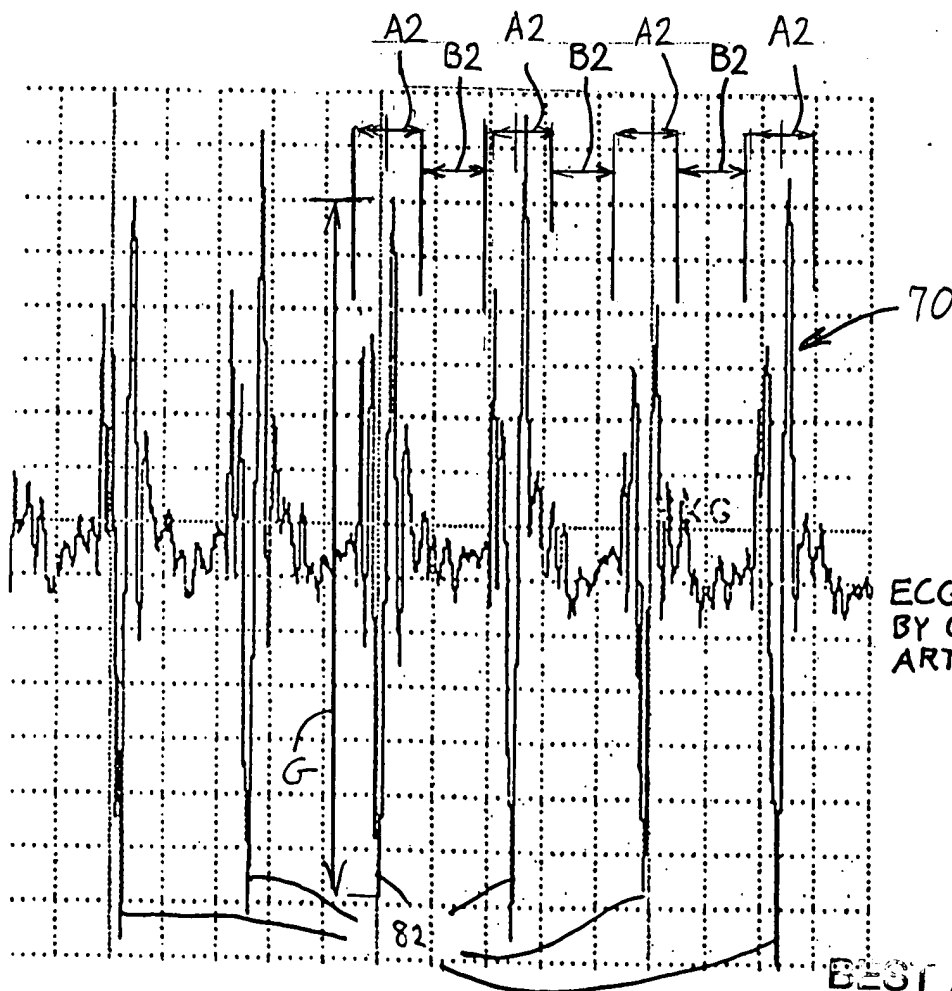

FIG. 5  
ECG OF VF CORRUPTED  
BY COMPRESSION  
ARTIFACTS

BEST AVAILABLE COPY

BEST AVAILABLE COPY

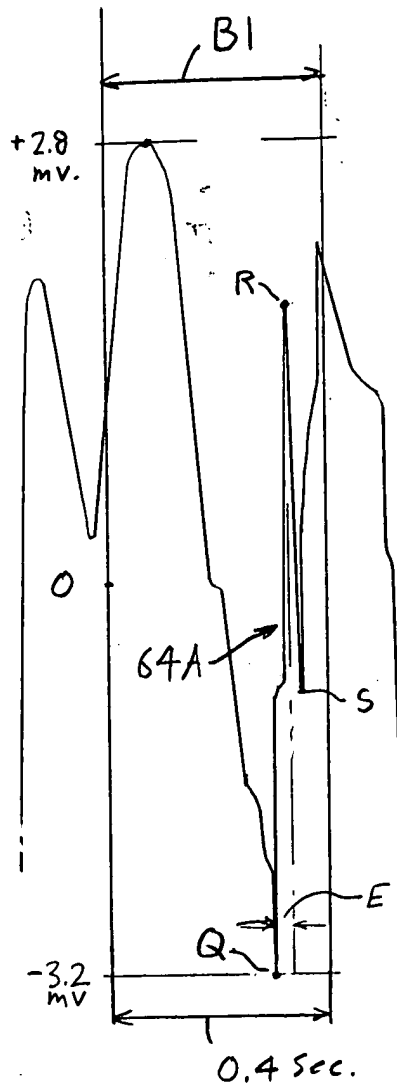

FIG. 6

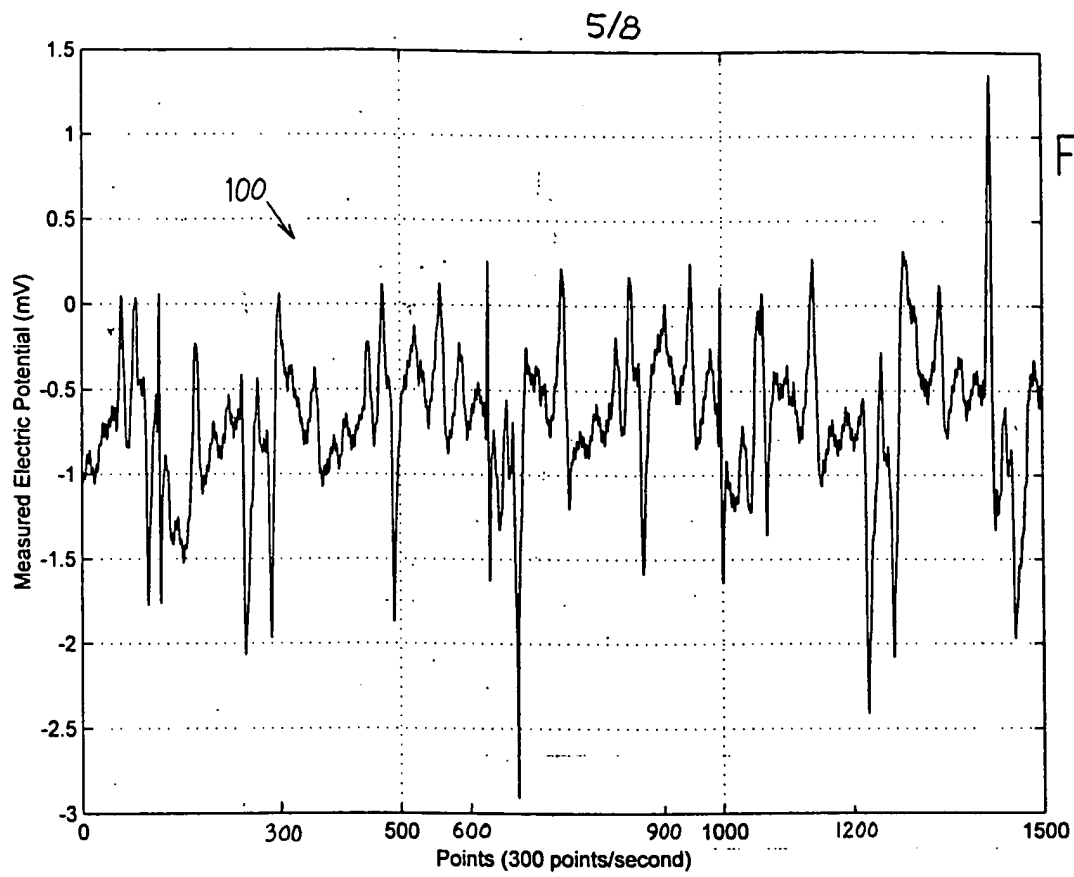

FIG. 7

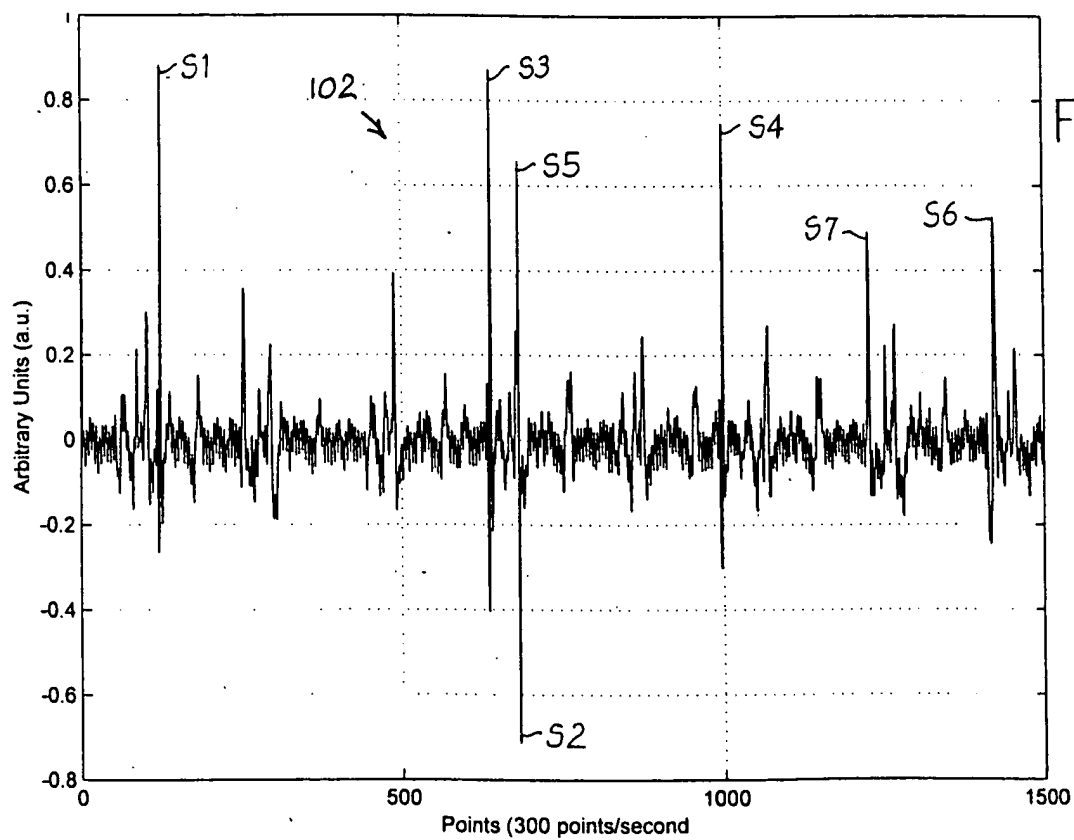

FIG. 8







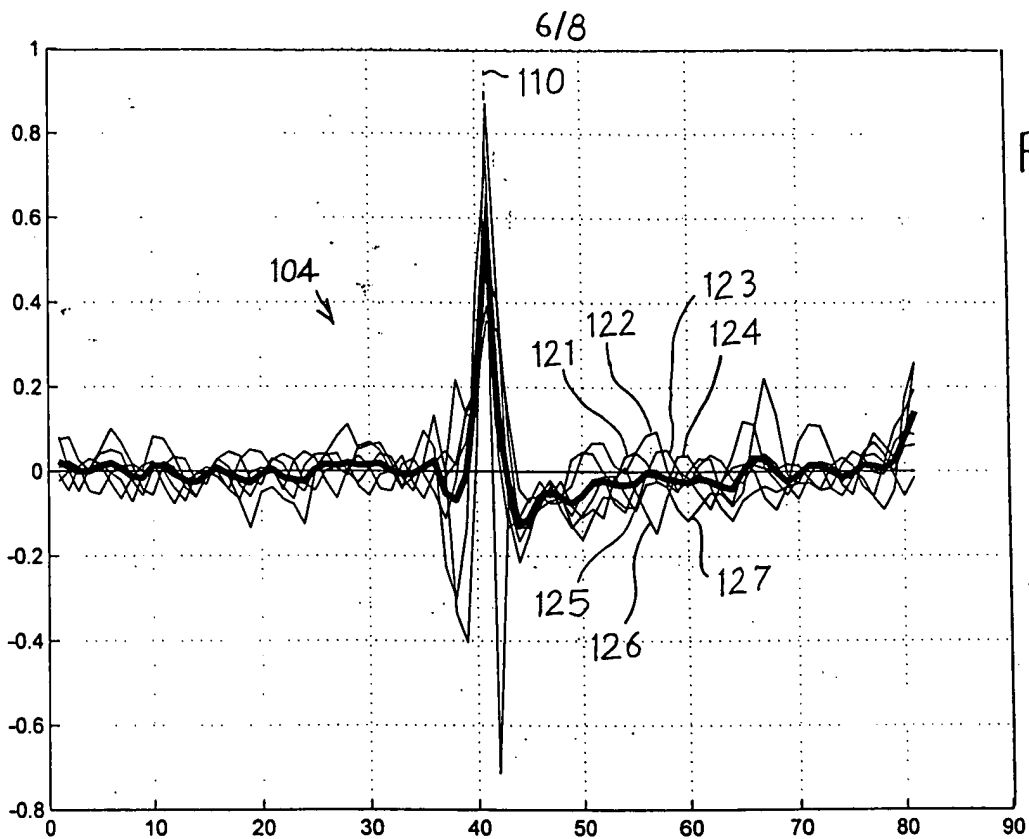

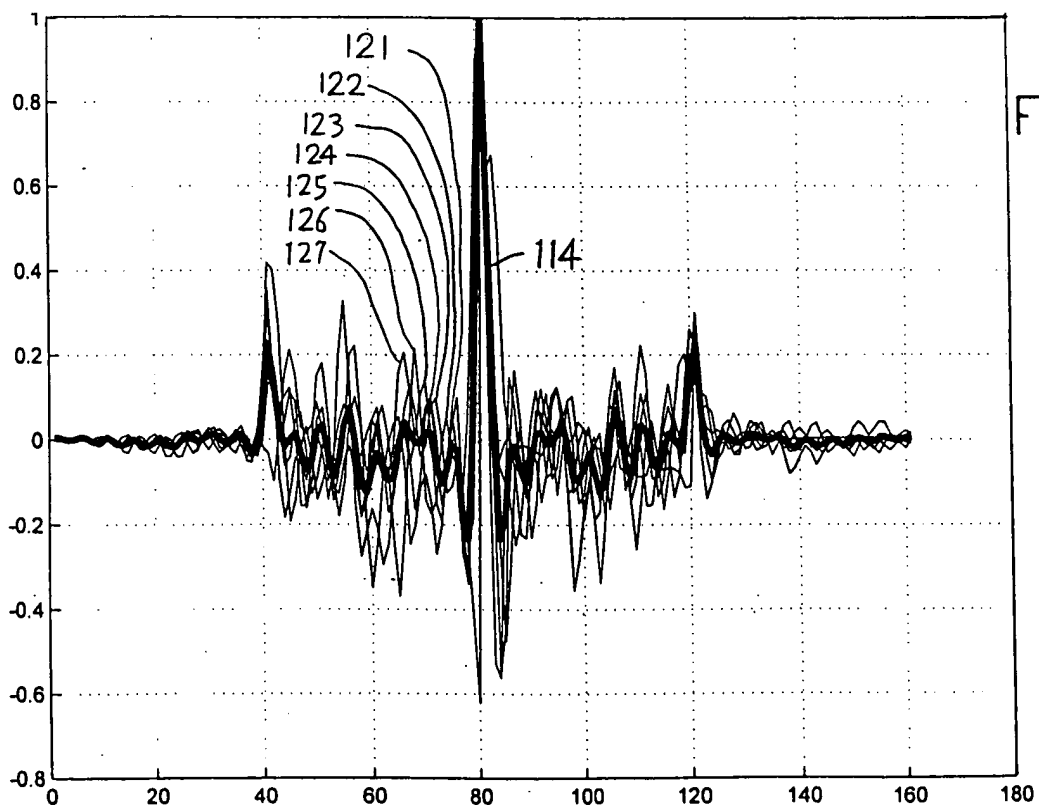

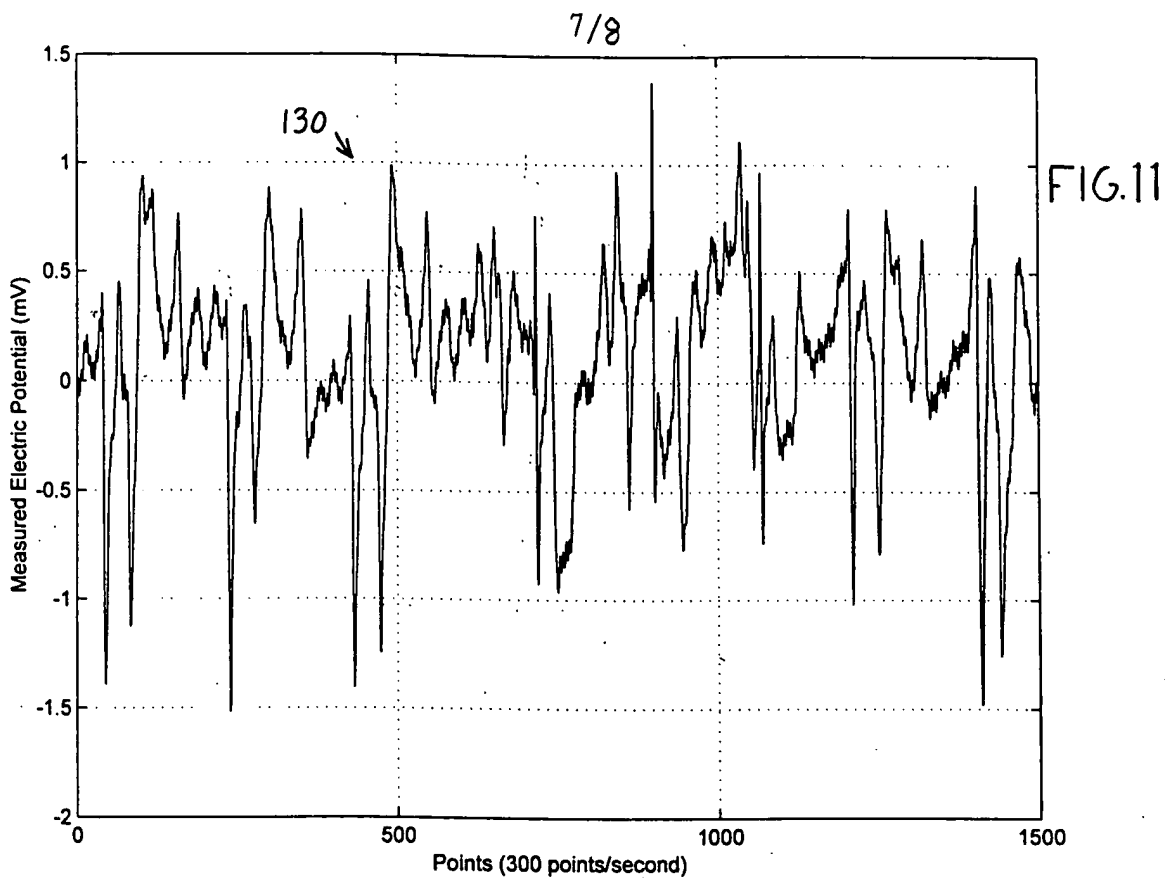

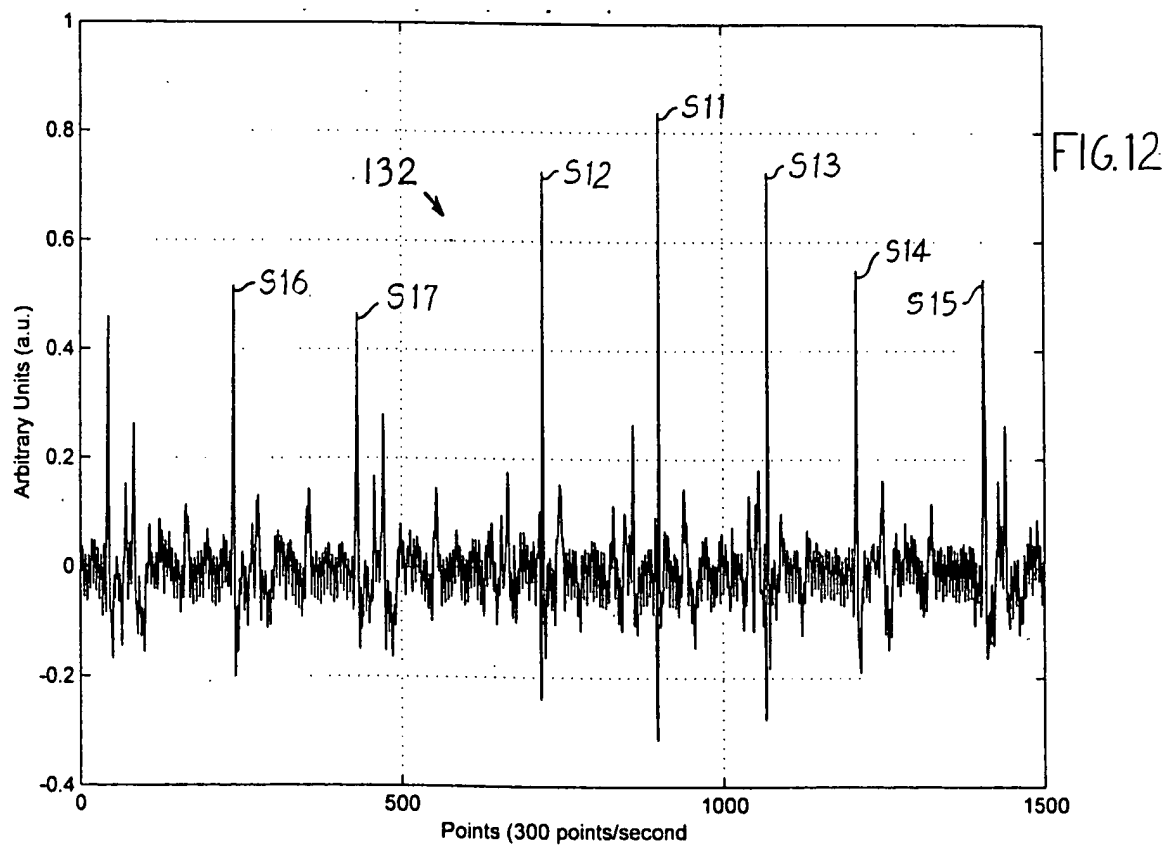

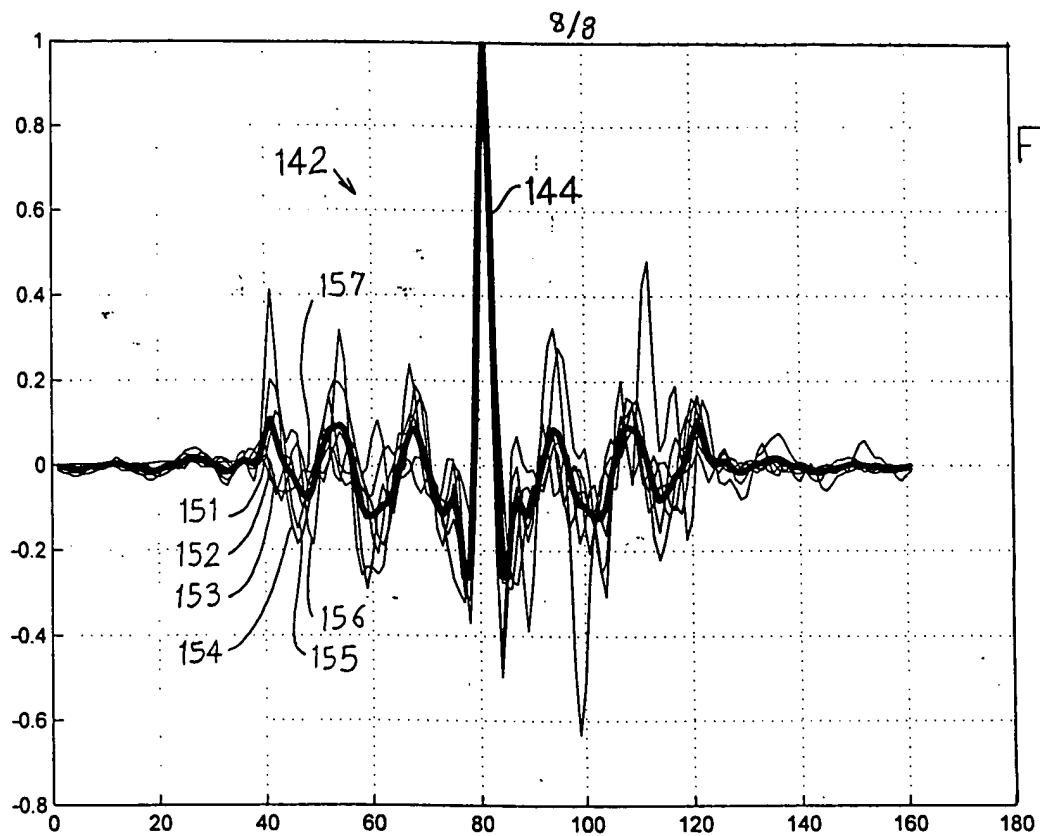

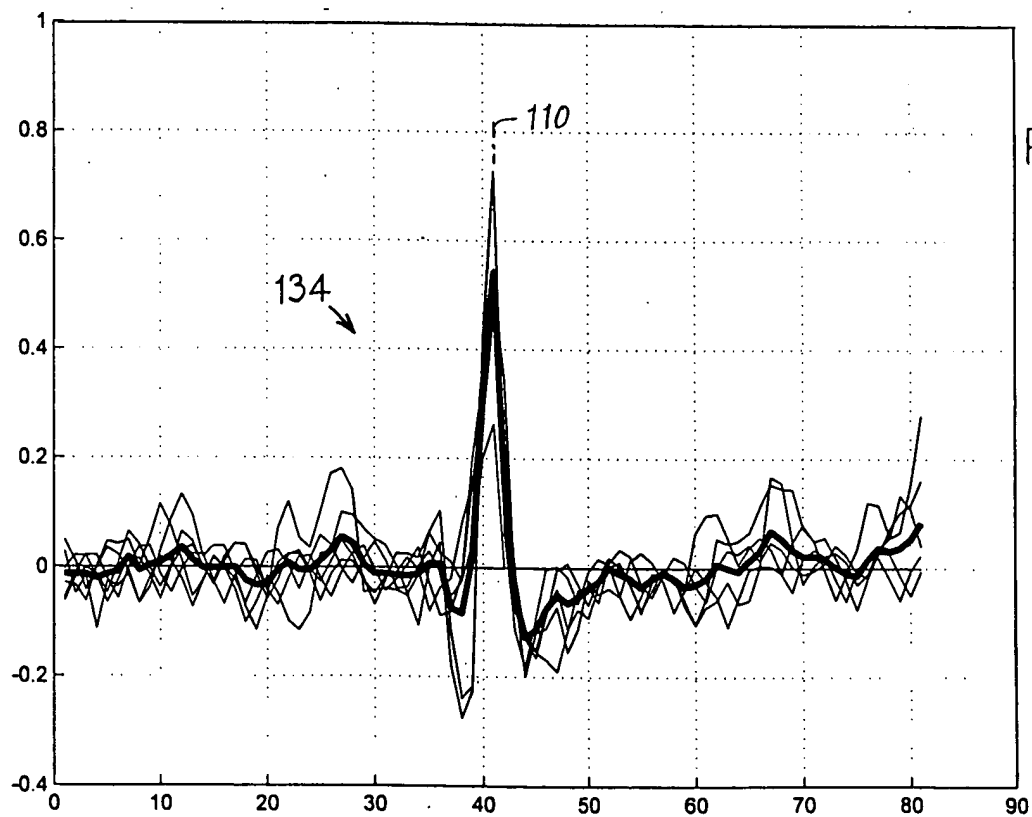

BEST AVAILABLE COPY